Fig. 1

**A**

**Normal prostatic epithelium**



**prostatic intraepithelial neoplasia**

**Prostate cancer**

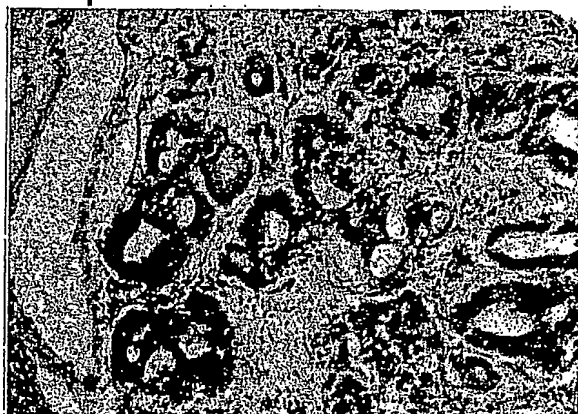

**B**

**pancreatic ductal adenocarcinoma**

**normal pancreatic duct**



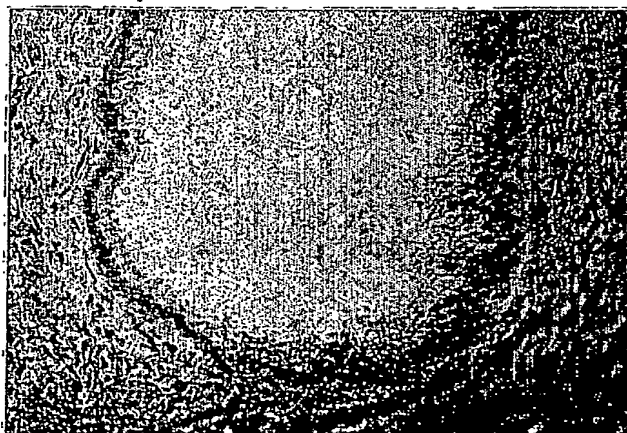

2 / 3

Fig. 2



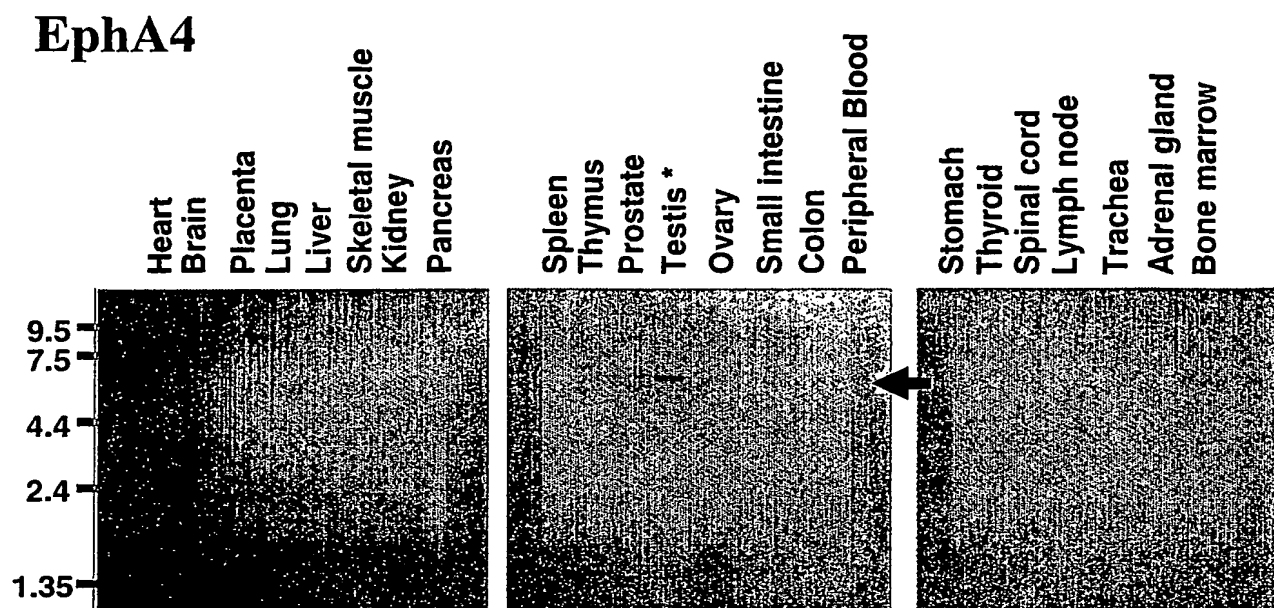

3 / 3

Fig. 3



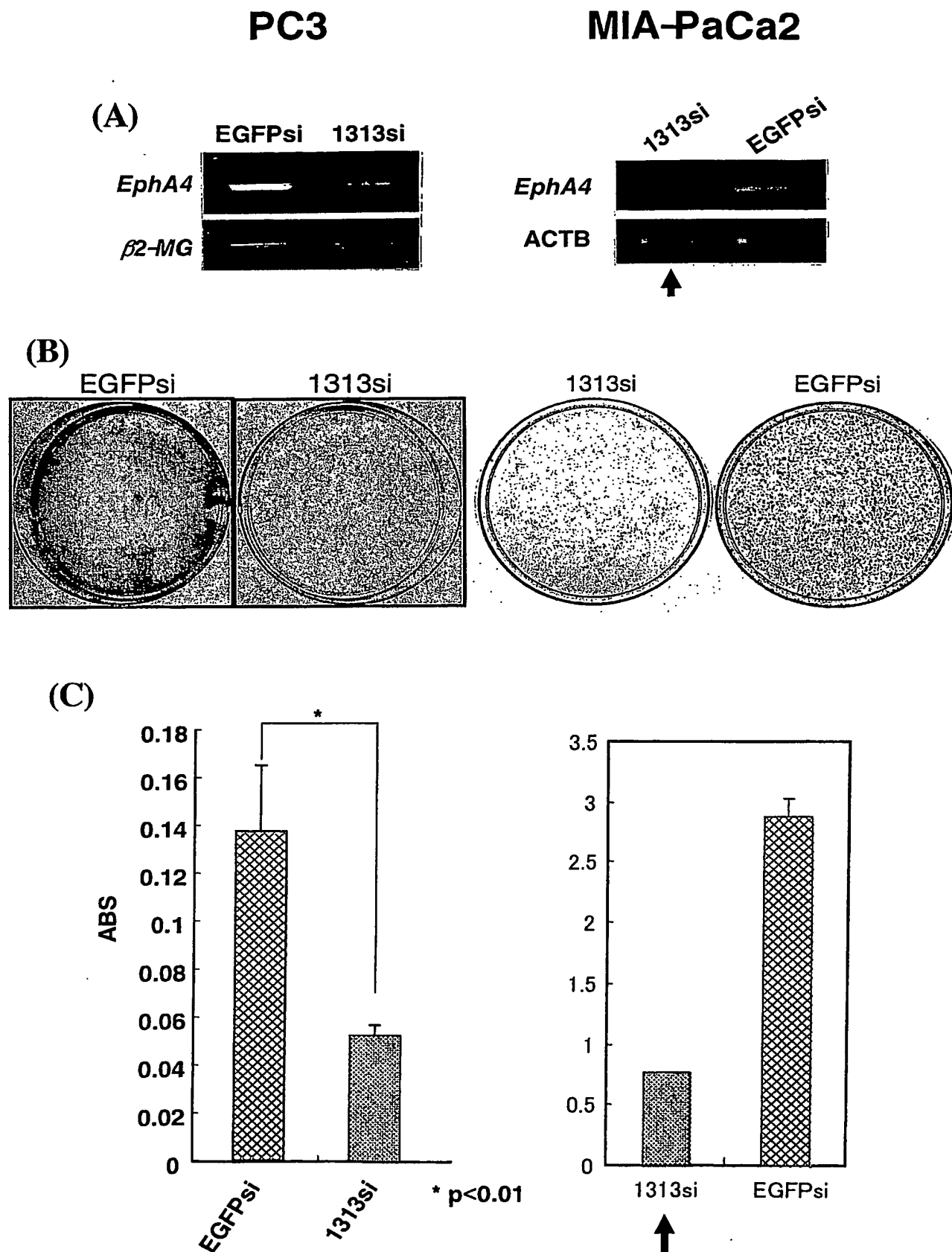

BEST AVAILABLE COPY